## Embryology2 Second week of development Morula

## Dr.Ban

During the first week the zygote undergoes cleavage divisions. When the cells number around sixteen the solid sphere of cells within the zona pellucida is referred to as a <u>morula</u>.

About the time the morula enters the uterine cavity, fluids begin to penetrate through the zona pellucida into the intercellular spaces of the inner cell mass. Gradually, the intercellular spaces become confluent, and finally, a single cavity, the blastocole forms.Cleavage continues as cellular differentiation. and then a blastocyst, consisting of embryoblast and trophoblast. At this time ZP disappears allowing implantation to occur.

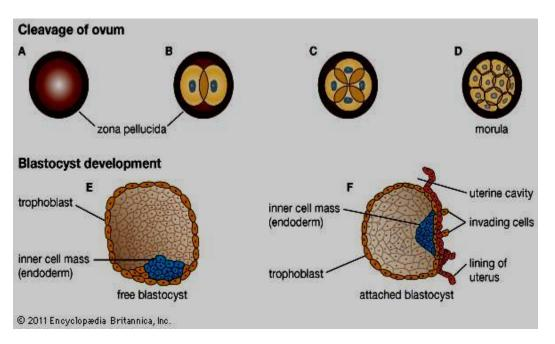

## Blastulation

Blastulation, the process of forming the blastocyst. Cells differentiate into an outer layer of cells called the trophoblast and an inner cell mass. The inner mass of cells differentiate to become embryoblasts and polarise at one end. They close together and form gap junctions, which facilitate cellular communication. This polarisation leaves a cavity, the blastocoel, creating a structure that is now termed the blastocyst.The resulting increase in size of the blastocyst causes it to hatch through the zone pellucida, which then disintegrates.

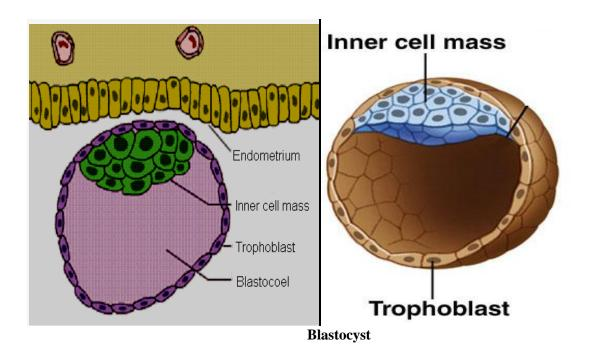

The zona pellucida disappears completely, and exposed cells of the trophoblast allow the blastocyst to attach itself to the endometrium, where it will implant.

The formation of the hypoblast and epiblast, which are the two main layers of the bilaminar germ disc, occurs at the beginning of the second week.

The embryoblast and the trophoblast will turn into two sub-layers.

• The embryoblast forms **embryonic disc**, which is a bilaminar disc of two layers, an upper layer called the epiblast (primitive ectoderm) and a lower layer called the hypoblast(primitive endoderm). The disc is stretched between what will become the **amniotic cavity** and the **yolk sac**.

• The trophoblast will develop two sub-layers: the cytotrophoblast, which is front of the syncytiotrophoblast, which in turn lies within the endometrium<sup>-</sup>

• At the embryonic pole,flattened cells form a thin membrane, the exocoelomic (Heuser) membrane that lines the inner surface of the cytotrophoblast . This membrane, together with the hypoblast, forms the lining of the exocoelomic cavity, or primitive yolk sac.

• The syncytiotrophoblast will grow and will enter a phase called lacunar stage, in which some vacuoles will appear and be filled by blood in the following days.

- An erosion of the endothelial lining of the maternal capillaries by the syncytiotrophoblastic cells of the sinusoids will form where the blood will begin to penetrate and flow through the trophoblast to give rise to the uteroplacental circulation.
- Implantation: after ovulation, the endometrial lining becomes transformed into a secretory lining in preparation of accepting the embryo. It becomes thickened, with its secretory glands becoming elongated, and is increasingly vascular.
- The placenta develops once the blastocyst is implanted, connecting the embryo to the uterine wall.
- The syncytiotrophoblast also produces human chorionic gonadotropin, a hormone that stimulates the release of progesterone from the corpus luteum.

• Progesterone enriches the uterus with a thick lining of blood vessels and capillaries so that it can oxygenate and sustain the developing embryo. The embryo is joined to the trophoblastic shell by a narrow connecting stalk that develops into the umbilical cord to attach the placenta to the embryo.

3

The second week of development is significant for:

- 1. The formation of the **bilaminar** disc (two-layers) - this will give rise to all the tissues and organs of the body epithelium-
- 2. The completion of implantation

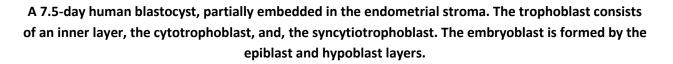

Mudoogo Edgar

Amnichlasts

Eoblast

Uterina

oland

Surface

Endometrial stroma

vessel

Syncytic

trophobias

totrophoblast

Blastocyst ca

Hypoblast Amniotic cavity

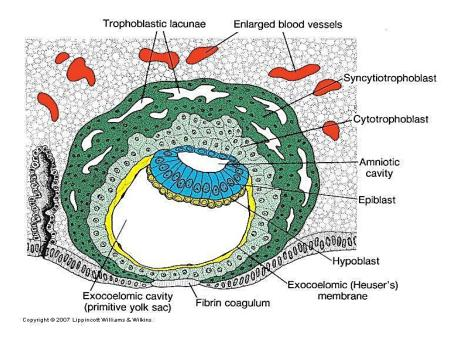

A 9-day human blastocyst. The syncytiotrophoblast shows a large number of lacunae. Flat cells form the exocoelomic membrane. The bilamlinar disc consists of a layer of columnar epiblast cells and a layer of cuboidal hypoblast cells.

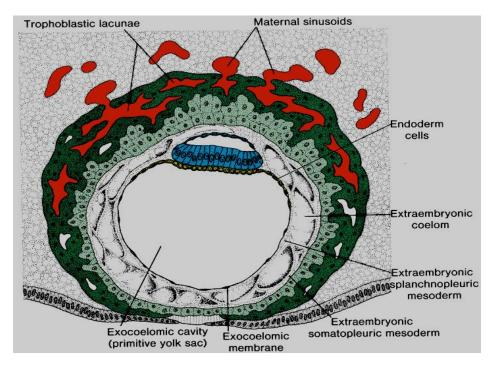

At 12<sup>th</sup> dayThe trophoblastic lacunae at the embryonic pole are in open connection with maternal sinusoids Extraembryonic mesoderm pro- liferates and fills the space between the exocoelomic membrane and the inner aspect of the trophoblast

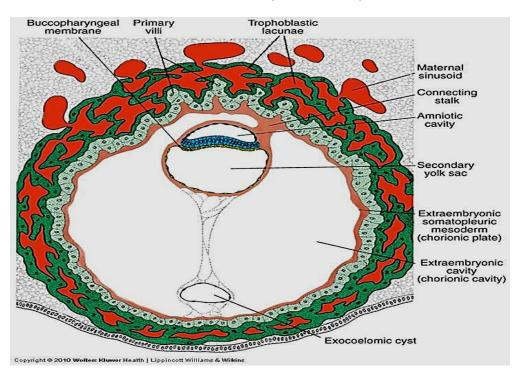

A 13-day human blastocyst. Trophoblastic lacunae are present at the embryonic as well as the embryonic pole, and the uteroplacental circulation has begun. Note the primary villi and the extraembryonic coelom or chorionic cavity.