Lecture 1

د.احمد القيسـي

The Scalp

Structure

The scalp consists of five layers, the first three of which are intimately bound together and move as a unit. To assist one in memorizing the names of the five layers of the scalp, use each letter of the word **SCALP** to denote the layer of the scalp

- Skin, which is thick and hair bearing and contains numerous sebaceous glands
- Connective tissue beneath the skin, which is fibrofatty, the fibrous septa uniting the skin to the underlying aponeurosis of the occipitofrontalis muscle. Numerous arteries and veins are found in this layer. The arteries are branches of the external and internal carotid arteries, and a free anastomosis takes place between them.
- Aponeurosis (epicranial), which is a thin, tendinous sheet that unites the occipital and frontal bellies of the ccipitofrontalis muscle. The lateral margins of the aponeurosis are attached to the temporal fascia. The subaponeurotic space is the potential space beneath the epicranial aponeurosis. It is limited in front and behind by the origins of the occipitofrontalis muscle, and it extends laterally as far as the attachment of the aponeurosis to the temporal fascia.
- Loose areolar tissue, which occupies the subaponeurotic space and loosely connects the epicranial aponeurosis to the periosteum of the skull (the pericranium). The areolar tissue contains a few small arteries, but it also contains some important emissary veins. The emissary veins are valveless and connect the superficial veins of the scalp with the diploic veins of the skull bones and with the intracranial venous sinuses.
- **P**ericranium, which is the periosteum covering the outer surface of the skull bones. It is important to remember that at the sutures between individual skull bones, the periosteum on the outer surface of the bones becomes continuous with the periosteum on the inner surface of the skull bones.

Muscle	Origin	Insertion	Nerve Supply
Muscle of Scalp			
Occipitofrontalis Occipital belly	Highest nuchal line of occipital bone	Epicranial aponeurosis	Facial nerve
Frontal belly	Skin and superficial fascia of eyebrows		

• Note that when this muscle contracts, the first three layers of the scalp move forward or backward, the loose areolar tissue of the fourth layer of the scalp allowing the aponeuros is to move on the pericranium. The frontal bellies of the occipitofrontalis can raise the eyebrows in expressions of surprise or horror.

Sensory Nerve Supply of the Scalp

The main trunks of the sensory nerves lie in the superficial fascia. Moving laterally from the midline anteriorly, the following nerves are present:

- 1. <u>The supratrochlear nerve</u>, a branch of the ophthalmic division of the trigeminal nerve, winds around the superior orbital margin and supplies the scalp. It passes backward close to the median plane and reaches nearly as far as the vertex of the skull.
- 2. <u>The supraorbital nerve</u>, a branch of the ophthalmic division of the trigeminal nerve, winds around the superior orbital margin and ascends over the forehead. It supplies the scalp as far backward as the vertex.
- 3. <u>The zygomaticotemporal nerve</u>, a branch of the maxillary division of the trigeminal nerve, supplies the scalp over the temple.
- 4. <u>The auriculotemporal nerve</u>, a branch of the mandibular division of the trigeminal nerve, ascends over the side of the head from in front of the auricle. Its terminal branches supply the skin over the temporal region.
- <u>5. The lesser occipital nerve</u>, a branch of the cervical plexus (C2), supplies the scalp over the lateral part of the occipital region and the skin over the medial surface of the auricle.
- <u>6. The greater occipital nerve</u>, a branch of the posterior ramus of the 2nd cervical nerve, ascends over the back of the scalp and supplies the skin as far forward as the vertex of the skull.

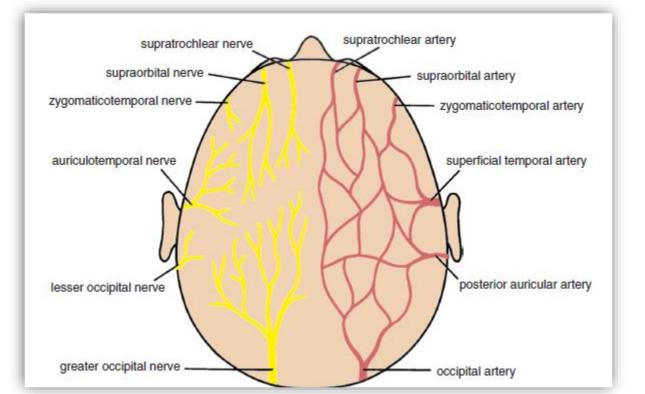

Arterial Supply of the Scalp

The scalp has a rich supply of blood to nourish the hair follicles, and, for this reason, the smallest cut bleeds profusely. The arteries lie in the superficial fascia. Moving laterally from the midline anteriorly, the following arteries are present:

In front of the ear

- 1. The supratrochlear and the supraorbital arteries, branches of the ophthalmic artery, ascend over the forehead in company with the supratrochlear and supraorbital nerves.
- 2. The superficial temporal artery, the smaller terminal branch of the external carotid artery, ascends in front of the auricle in company with the auriculotemporal nerve. It divides into anterior and posterior branches, which supply the skin over the frontal and temporal regions. *Behind the ear*
- 3. <u>The posterior auricular artery</u>, a branch of the external carotid artery, ascends behind the auricle to supply the scalp above and behind the auricle.
- 4. <u>The occipital artery</u>, a branch of the external carotid artery, ascends from the apex of the posterior triangle, in company with the greater occipital nerve. It supplies the skin over the back of the scalp and reaches as high as the vertex of the skull. Supratrochlear artery

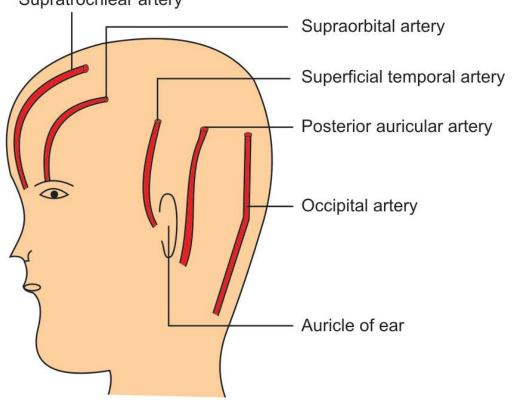

Venous Drainage of the Scalp

- 1. <u>The supratrochlear and supraorbital veins</u> unite at the medial margin of the orbit to form the angular vein and further continue as the facial vein.
- 2. <u>The superficial temporal vein</u> unites with the <u>maxillary vein</u> in the substance of the parotid gland to form the retromandibular vein.
- <u>3. The posterior auricular vein</u> unites with the posterior division of the retromandibular vein, just below the parotid gland, to form the external jugular vein.
- 4. <u>The occipital vein</u> drains into the suboccipital venous plexus, which lies beneath the floor of the upper part of the posterior triangle; the plexus in turn drains into the vertebral veins or the internal jugular vein. The veins of the scalp freely anastomose with one another and are connected to the diploic veins of the skull bones and the intracranial venous sinuses by the valveless emissary veins.

Lymph Drainage of the Scalp

Lymph vessels in the anterior part of the scalp and forehead drain into the submandibular lymph nodes. Drainage from the lateral part of the scalp above the ear is into the superficial parotid (preauricular) nodes; lymph vessels in the part of the scalp above and behind the ear drain into the mastoid nodes. Vessels in the back of the scalp drain into the occipital nodes.

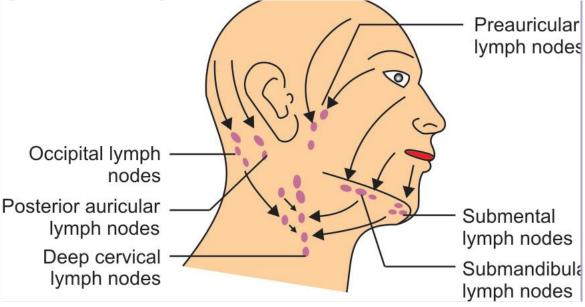

Clinical Significance of the Scalp Structure

It is important to realize that the skin, the subcutaneous tissue, and the epicranial aponeurosis are closely united to one another and are separated from the periosteum by loose areolar tissue. The skin of the scalp possesses numerous sebaceous glands, the ducts of which are prone to infection and damage by combs. For this reason, sebaceous cysts of the scalp are common.

Lacerations of the Scalp

The scalp has a profuse blood supply to nourish the hair follicles. Even a small laceration of the scalp can cause severe blood loss. It is often difficult to stop the bleeding of a scalp wound because the arterial walls are attached to fibrous septa in the subcutaneous tissue and are unable to contract or retract to allow blood clotting to take place. Local pressure applied to the scalp is the only satisfactory method of stopping the bleeding.

Because of the profuse blood supply, it is often possible to replace large areas of scalp that are only hanging to the skull by a narrow pedicle. Suture them in place, and necrosis will not occur. The tension of the epicranial aponeurosis, produced by the tone of the occipitofrontalis muscles, is important in all deep wounds of the scalp. If the aponeurosis has been divided, the wound will gape open. For satisfactory healing to take place, the opening in the aponeurosis must be closed with sutures. Often, a wound caused by a blunt object such as a baseball bat closely resembles an incised wound. This is because the scalp is split against the unyielding skull, and the pull of the occipitofrontalis muscles causes a gaping wound.

Head injury resulting in soft tissue damage can cause collection of blood in the loose subaponeurotic layer of scalp which is continuous with the upper eye lid. The blood easily tracks down anteriorly over the eyelids leading to discoloration of the eye known as black eye. The spread of this collection is limited posteriorly and laterally due to attachment of the aponeurosis to the supranuchal lines and to the zygomatic arches at these points.

Infections of the scalp tend to remain localized and are usually painful because of the abundant fibrous tissue in the subcutaneous layer. Occasionally, an infection of the scalp spreads by the emissary veins, which are valveless, to the skull bones, causing osteomyelitis. Infected blood in the diploic veins may travel by the emissary veins farther into the venous sinuses and produce venous sinus thrombosis. Blood or pus may collect in the potential space beneath the epicranial aponeurosis. It tends to spread over the skull, being limited in front by the orbital margin, behind by the nuchal lines, and laterally by the temporal lines. On the other hand, subperiosteal blood or pus is limited to one bone because of the attachment of the periosteum to the sutural ligaments.

- Cephalhaematoma: It is the collection of blood below the periosteal layer of scalp due to an injury. The swelling due to the haematoma is localized over the particular bone involved as the periosteum is adherent to the underlying bone at the sutures which limits its spread. In a new born, this has to be differentiated from caput formation.
- Caput is the collection of fluid in the loose areolar tissue of scalp due to forces of labour. The swelling due to caput is generally diffuse and more on the dependant areas instead of a particular bone. The collection of caput crosses the sutures and the midline as it is not limited by sutures. Caput disappears in 24 to 48 hours of birth while cephalhaematoma may take upto 4 to 7 days to disappear.

• Dangerous layer of the scalp: The layer of loose areolar tissue is often called as dangerous layer of the scalp because it lodges the emissary veins. These veins do not have any valves. Hence, if there is any infection of scalp it can travel along the emissary veins into the intracranial dural venous sinuses leading to thrombosis of the sinuses.





